

# Use of Polymeric Membrane Dressings\* After Occlusive Deep Facial and Neck Chemical Peel Improves Outcomes

#### **PURPOSE:**

Pain, severe edema, extensive drainage, scabbing, long lasting redness, pigment alterations, delayed healing, contact dermatitis and infections can be complications after occlusive deep chemical peels. Minimizing or eliminating these potential complications facilitates early return to normal daily activities as well as optimizes the desired final outcomes from the procedures.

### **RATIONALE:**

Polymeric membrane dressings help reduce edema, pain, and inflammation when applied to burns, abrasions and other wounds. The dressings have also been shown to reduce inflammation, edema, bruising and pain when applied over injury sites where the skin is unbroken, such as sprains, strains and contusions. The dressings have been shown to decrease inflammation by altering the nociceptor response at and around the injury site. The nociceptor response to injury results in edema and inflammation as well as the sensations of pain, itching and burning at and around the site of injury.

# LEARNING OBJECTIVES:

- Outline the common complications commonly associated with deep chemical peels.
- 2. Recognize that polymeric membrane dressings directly address edema, bruising and inflammation as well as the sensations of pain, itching and burning at and around the site of injury.



10 NOVEMBER: 85-year-old female underwent deep chemical peel procedure.

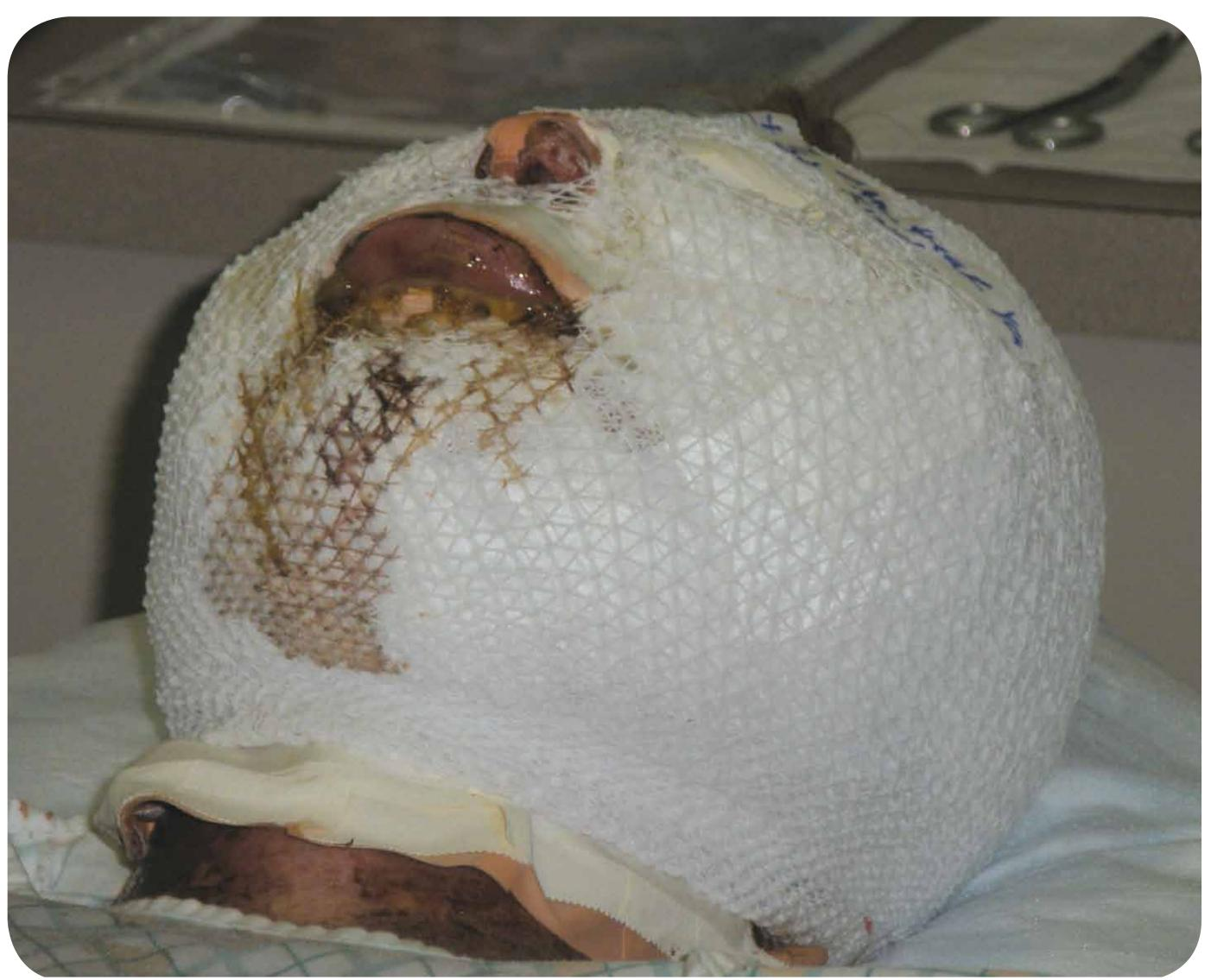

11 NOVEMBER: Deep chemical peel completed after 24 hrs.

Daniel Man MD, Paul Aleksinko, MD | Dr. Man Aesthetic Surgery Center | Boca Raton, Florida 33486 USA

3. Illustrate polymeric membrane dressings' role in improving patient recovery and increased comfort level after deep chemical peels.

#### **METHODS:**

Retrospective case series analysis of 20 patients undergoing extensive occlusive deep chemical peels was conducted. When the occlusive material was removed 24 hrs after application, the faces and necks were cleansed and appropriate sized sterile silver polymeric membrane dressings applied. The dressings were replaced 24 hours later and then at 3 day intervals with final removal on post-procedure day 10.

The results were evaluated compared to the historical outcomes achieved by the practice's historical practices which included: rinses of saline, water, vinegar and antibacterial soap to clean the wounds; antibacterial ointment was then applied.

This case study was unsponsored. Ferris Mfg. Corp. contributed to this poster design and presentation.

\*PolyMem<sup>®</sup> Silver<sup>®</sup> Dressings are made by Ferris Mfg. Corp., Burr Ridge, IL 60527 USA 800.POLYMEM (765.9636) • www.polymem.com

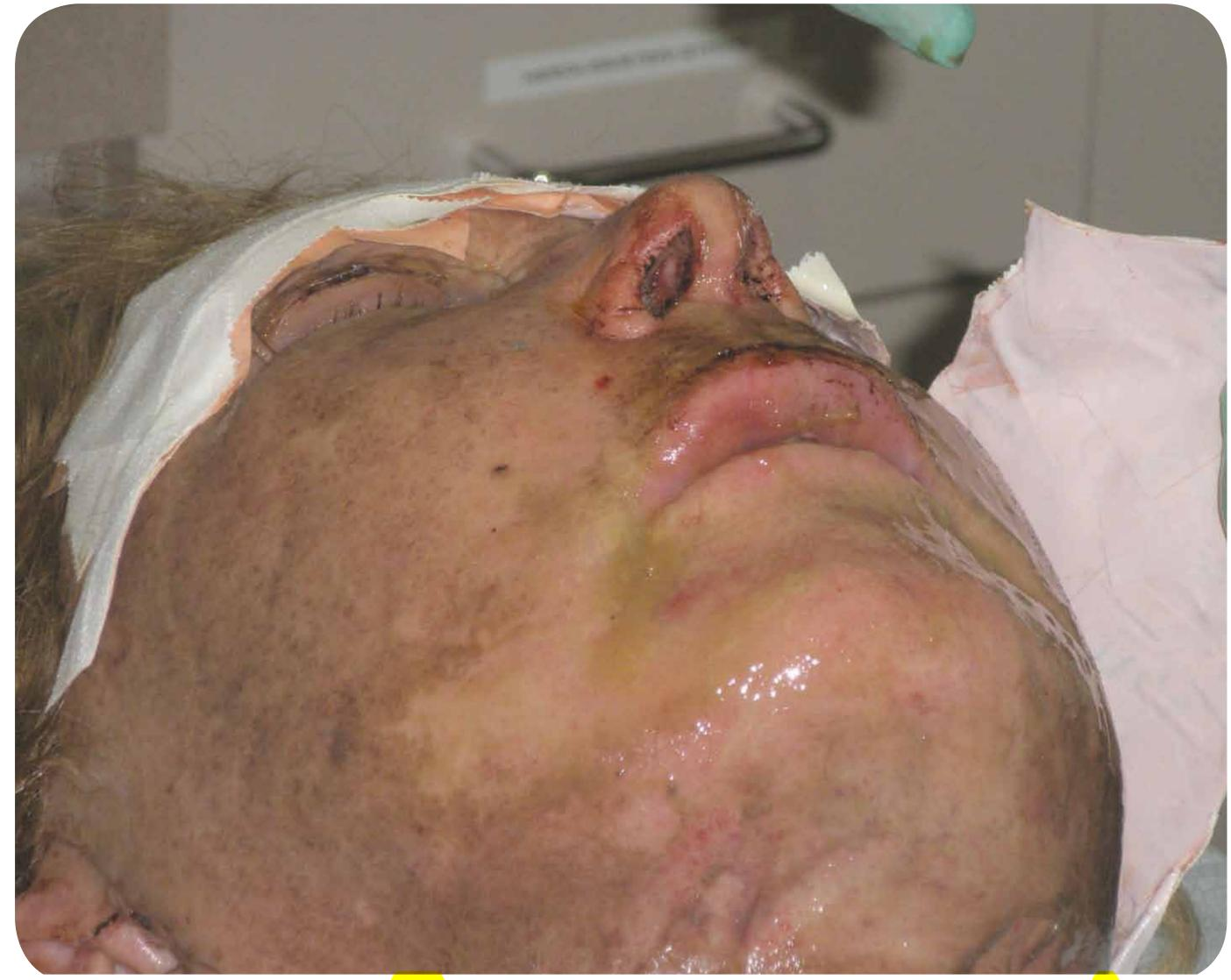

11 NOVEMBER: Occlusive plastic film removal.

#### **RESULTS:**

The occlusive deep chemical peel procedures were performed on 1 male and 19 females with an average age of 66 years (range 45-85). The use of the polymeric membrane dressings resulted in significant reduction in drainage and edema while eliminating scabbing, which helps eliminate risk of scarring and infections. After application of the dressings, the patients' faces and necks were painfree allowing patients to greatly reduce and often eliminate post-procedure pain medication. The use of the dressings shortened the healing time to 7 days from the anticipated 10-21 days. The expected post-procedure severe skin redness was greatly reduced in 2-4 weeks compared to the customary 2-3 months. The dressings also reduced the itching and stinging often experienced during the first week after the procedure. Use of polymeric membrane dressings reduced post-procedure skin pigmentation alterations and eliminated delayed healing, infection and signs of contact dermatitis.

#### **CONCLUSIONS:**

The dressings optimized the final outcome in a shorter amount of time while enhancing patient comfort. Polymeric membrane dressings are now a standard part of this treatment.

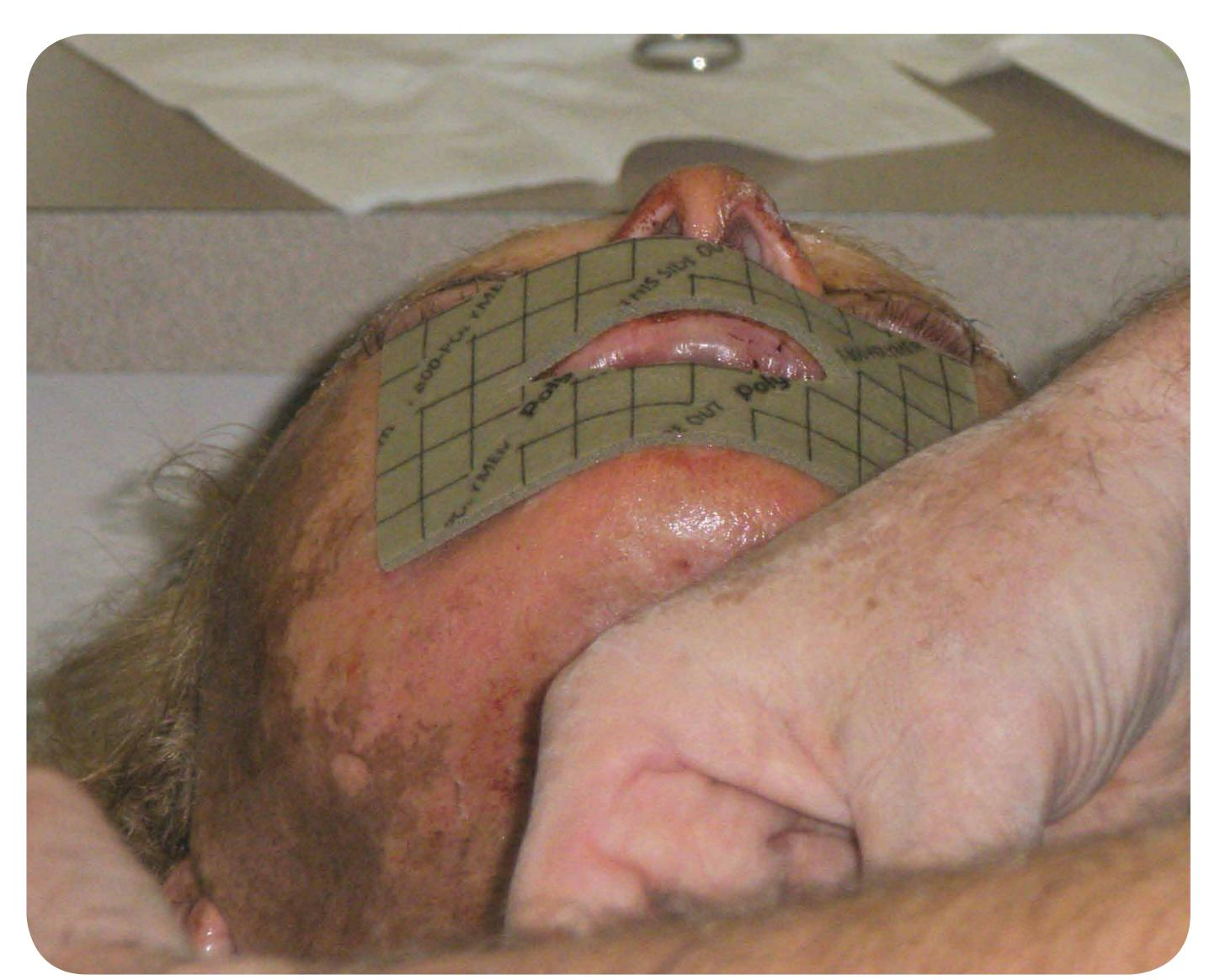

11 NOVEMBER: Silver polymeric membrane dressings cut and applied in order to reduce risk of infection.



11 NOVEMBER: Patient is completely comfortable in a few hours after dressing application.

## **BIBLIOGRAPHY:**

- Fischer TC, Perosino E, Poli
   F, Viera MS, Dreno B. For the
   Cosmetic Dermatology European
   Expert Group. Chemical peels in
   aesthetic dermatology: an update
   2009. Eur Acad Dermatol Venereol.
   2009 Sep 8. [Epub ahead of print].
- 2. Khunger N; IADVL Task Force.
  Standard guidelines of care for
  chemical peels. Indian J Dermatol
  Venereol Leprol. 2008 Jan; 74
  Suppl:S5-12.
- Landau M. Chemical peels.
   Clin Dermatol. 2008 Mar-Apr; 26(2):200-8.
- 4. Clay CS, Chen WYJ. Wound pain: the need for a more understanding approach. Journal of Wound Care. 2005 April; 14(4):181-184.
- Holzer P. Maggi CA. Dissociation of dorsal root ganglion into afferent and efferent-like neurons. Neuroscience, 1998; 86(2):389-398.

- Camacho FM. Medium-depth and deep chemical peels. J Cosmet Dermatol. 2005 Jun; 4(2):117-28.
- Beitz AJ, Newman A, Kahn AR, Ruggles T, Eikmeier L. A Polymeric Membrane Dressing with Antinociceptive Properties: Analysis with a Rodent Model of Stab Wound Secondary Hyperalgesia. The Journal of Pain: Feb 2004;5(1):38-47.
- Kahn AR, Sessions RW, Apasova EV. A Superficial Cutaneous Dressing Inhibits Pain, Inflammation and Swelling in Deep Tissues. Poster. World Pain Conference. July 15-21, 2000.
- Sessions RC. Can a drug-free dressing decrease inflammation and wound pain? What does the evidence say? Poster. 41st Annual WOCN Conference. June 6-10, 2009. St. Louis, MO.

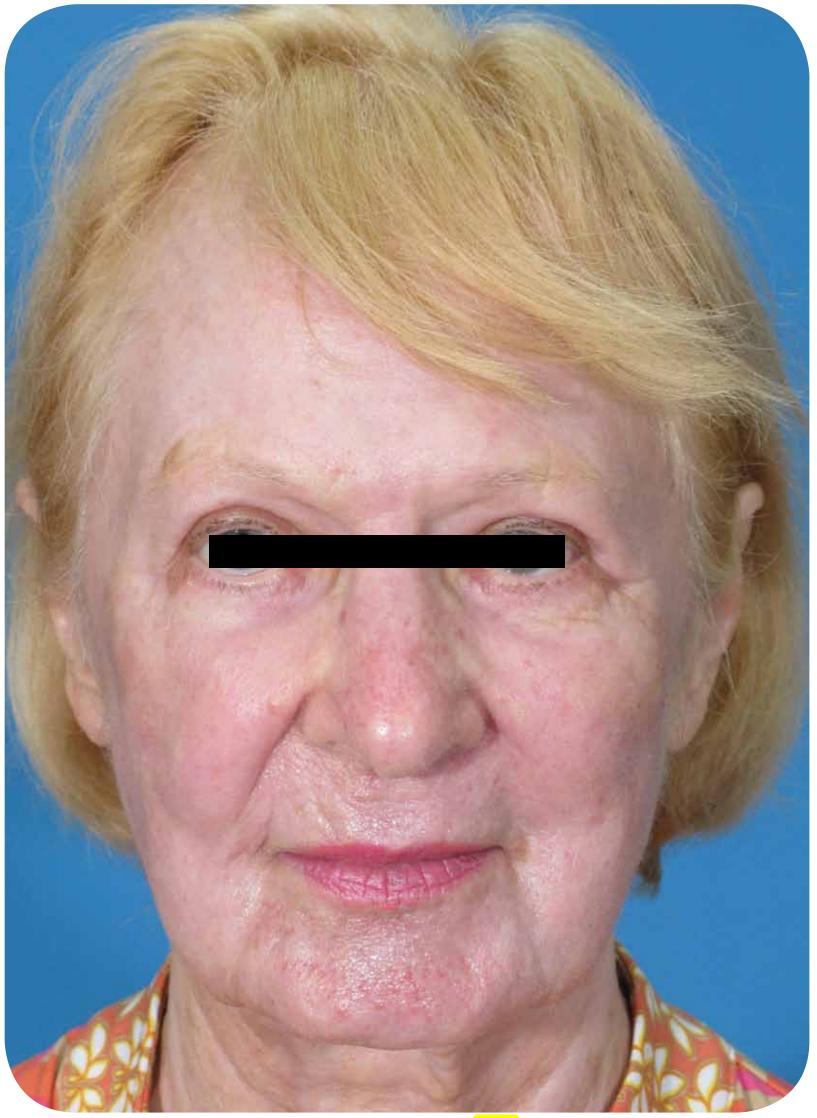

4 WEEKS LATER: Excellent results apparent with this dressing approach.